Supplementary material to article by Y. Watanabe et al. "A Case of Toxic Epidermal Necrolysis Induced by Allopurinol with Human Herpesvirus-6 Reactivation"



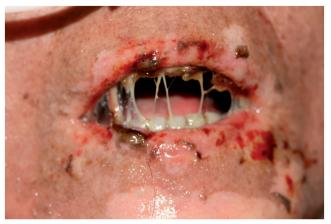

*Fig. S1.* Clinical features of the lips and oral mucosa. Painful haemorrhagic erosions on the lips and oral mucosa on day 9.